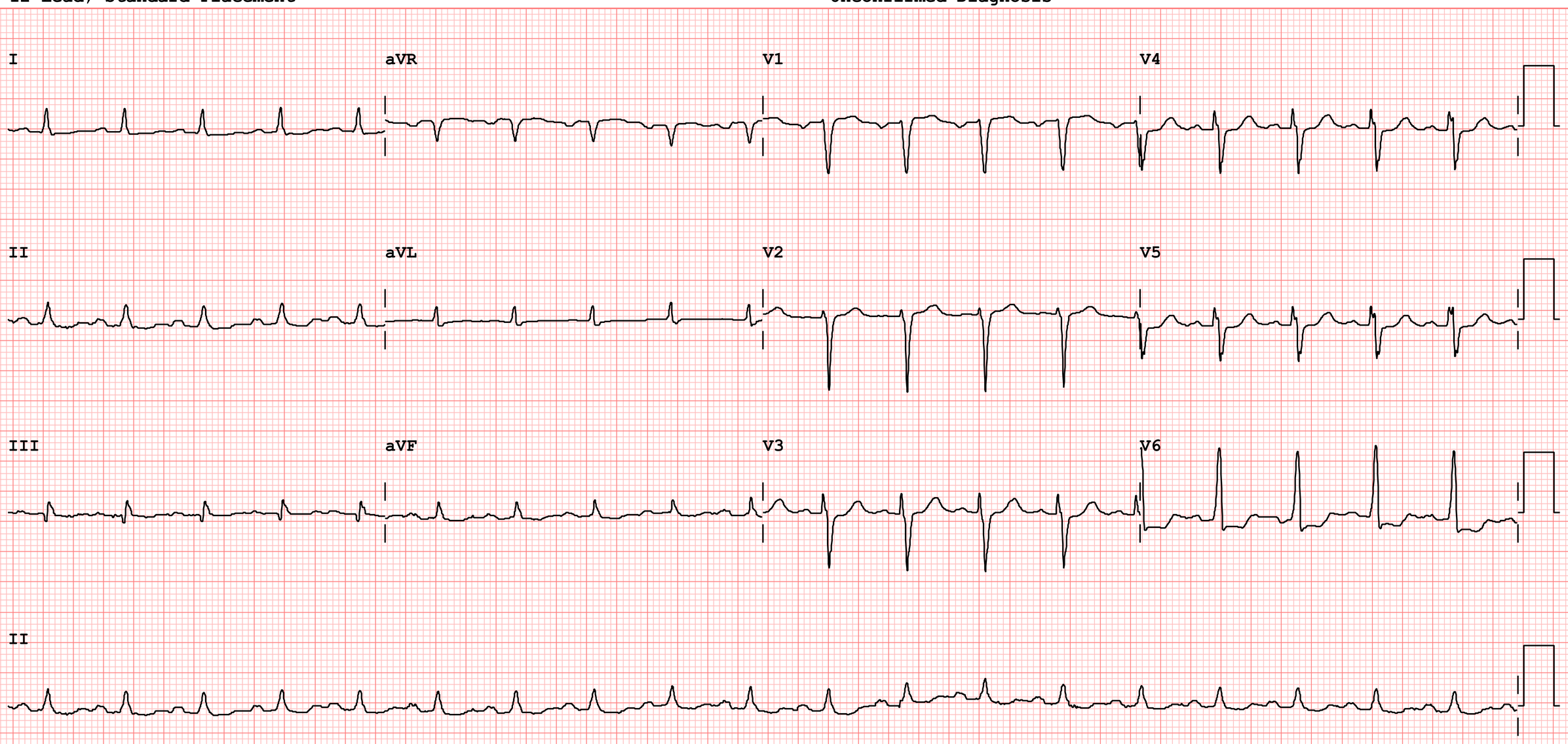
**RAFIAHMED KHAN** 15/02/2024 12:56:50

51 Years Male SRINIVASA HEART CENTRE,HNK,WGL.

| | | |
|---|---|---|
| Rate | 115 | . SINUS TACHYCARDIA.....rate> 99 |
| RR | 522 | . LOW VOLTAGE, EXTREMITY LEADS.....all extremity leads <0.5mV |
| PR | 166 | . ABNORMAL R-WAVE PROGRESSION, LATE TRANSITION.....QRS area<0 in V5/V6 |
| QRSD | 98 | . NONSPECIFIC T ABNORMALITIES, LATERAL LEADS.....T <-0.10mV, I aVL V5 V6 |
| QT | 383 | . PROLONGED QT INTERVAL.....QTc >500mS |
| QTcB | 530 | |
| QTcF | 476 | |
| --AXIS-- | | |
| P | 26 | |
| QRS | 41 | |
| T | 266 | |

- ABNORMAL ECG -

12 Lead; Standard Placement Unconfirmed Diagnosis




Device: Speed: 25 mm/sec Limb: 10 mm/mV Chest: 10.0 mm/mV F 60~ 0.15-150 Hz 100B CL P?